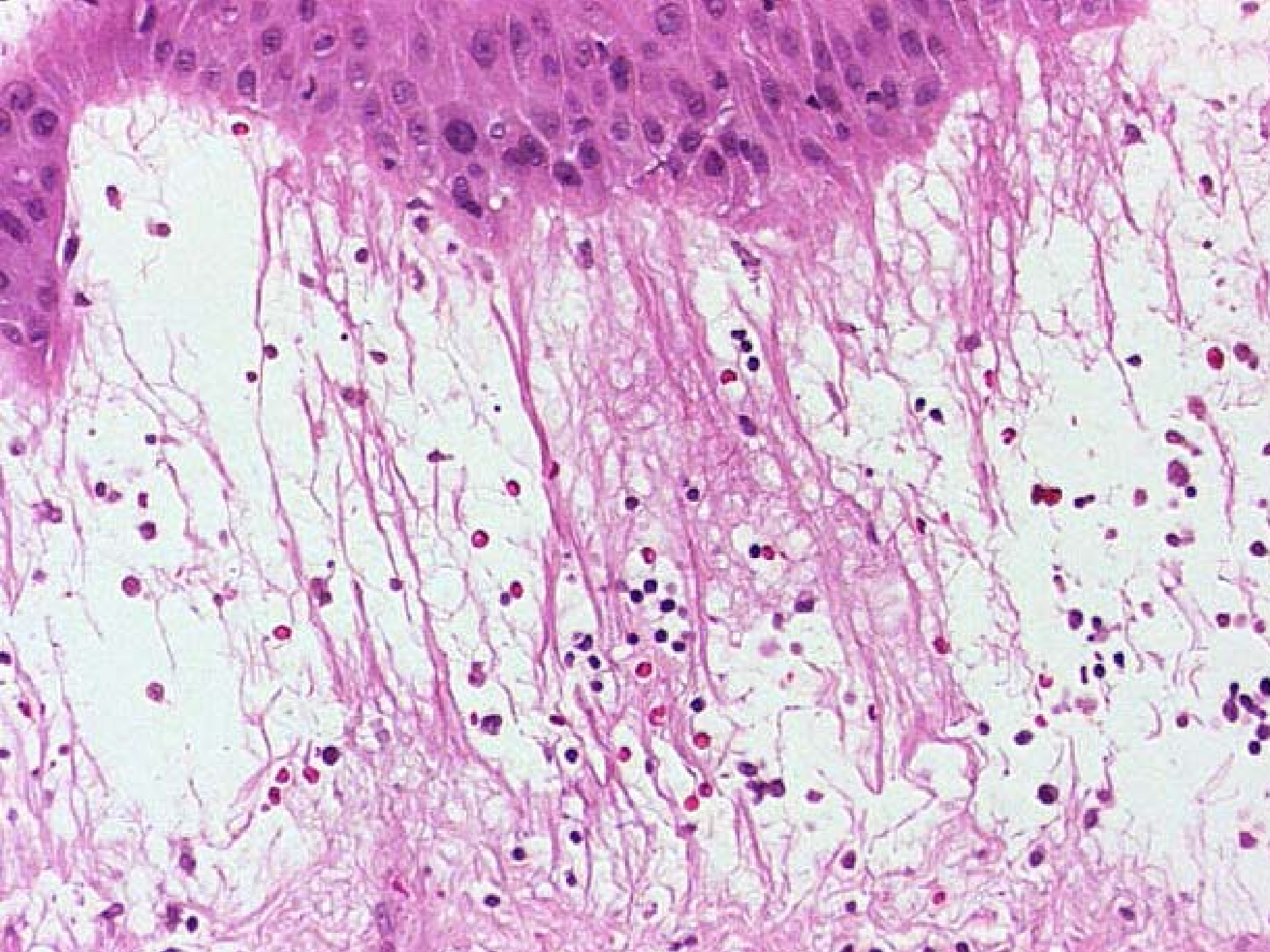




Polymorphous Light Eruption

Pearls

- Papillary dermal edema
- Superficial and deep perivascular dermatitis

